Charak dhar DIAGNOSTICS Pvt. Ltd.

292/05, Tulsidas Marg, Basement Chowk, Lucknow-226 003 Phone: 0522-4062223, 9305548277, 8400888844 9415577933, 9336154100, Tollfree No.: 8688360360 E-mail: charak1984@gmail.com

CMO Reg. No. RMEE 2445133 NABL Reg. No. MC-2491 Certificate No. MIS-2023-0218

| Patient Name | : Mr.ABHISHEK TIWARI |
|----------------|----------------------|
| Age/Gender | : 25 Y/M |
| Lab No | : 10139001 |
| Referred By | : Dr.NIRUPAM PRAKASH |
| Refer Lab/Hosp | : CGHS (DEBIT) |
| Doctor Advice | AFB,FNAC |
| | |

PR.

Visit No: CHA250041706Registration ON: 08/Mar/2025 11:02AMSample Collected ON: 08/Mar/2025 11:04AMSample Received ON: 08/Mar/2025 11:31AMReport Generated ON: 08/Mar/2025 02:52PM



(FNAC)FINE NEEDLE ASPIRATION CYTOLOGY (FNAC) REPORT 353/25-- <u>CYTOLOGICAL EXAMINATION REPORT</u>

SOURCE OF MATERIAL : Left cervical swelling

<u>MICROSCOPY</u> : Smears show polymorphous population of lymphoid cells along with numerous

atypical mononuclear and multinuclear cells having enlarged nucleus, prominent nucleoli with

ill defined cytoplasm. Background shows RBCs.

IMPRESSION : F/S/O HODGKIN'S LYMPHOMA.

ADVISE : Biopsy for confirmation.





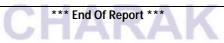

DR. NISHANT SHARMA DR. SHADAB PATHOLOGIST PATHOLOGIST

Dr. SYED SAIF AHMAD T MD (MICROBIOLOGY) Page 1 of 1

[Checked By]

Print.Date/Time: 10-03-2025 00:03:27 *Patient Identity Has Not Been Verified. Not For Medicolegal