

Patient Name : Ms.KANEEZ FATIMA	Visit No : CHA250042802
Age/Gender : 84 Y/F	Registration ON : 10/Mar/2025 10:16AM
Lab No : 10140097	Sample Collected ON : 10/Mar/2025 10:19AM
Referred By : Dr.ATUL CHAND RASTOGI	Sample Received ON : 10/Mar/2025 10:27AM
Refer Lab/Hosp : CHARAK NA	Report Generated ON : 10/Mar/2025 12:46PM
Doctor Advice : RANDOM,CREATININE,CBC (WHOLE BLOOD),CHEST PA	



Test Name	Result	Unit	Bio. Ref. Range	Method
CBC (COMPLETE BLOOD COUNT)				
Hb	11.1	g/dl	12 - 15	Non Cyanide
R.B.C. COUNT	4.30	mil/cmm	3.8 - 4.8	Electrical Impedence
PCV	34.3	%	36 - 45	Pulse hieght detection
MCV	79.6	fL	80 - 96	calculated
MCH	25.8	pg	27 - 33	Calculated
MCHC	32.4	g/dL	30 - 36	Calculated
RDW	15.9	%	11 - 15	RBC histogram derivation
RETIC	1.0 %	%	0.5 - 2.5	Microscopy
TOTAL LEUCOCYTES COUNT	21050	/cmm	4000 - 10000	Flocytometry
DIFFERENTIAL LEUCOCYTE COUNT				
NEUTROPHIL	95	%	40 - 75	Flowcytometry
LYMPHOCYTES	3	%	25 - 45	Flowcytometry
EOSINOPHIL	0	%	1 - 6	Flowcytometry
MONOCYTE	2	%	2 - 10	Flowcytometry
BASOPHIL	0	%	00 - 01	Flowcytometry
PLATELET COUNT	401,000	/cmm	150000 - 450000	Elect Imped..
PLATELET COUNT (MANUAL)	401000	/cmm	150000 - 450000	Microscopy .
Absolute Neutrophils Count	19,998	/cmm	2000 - 7000	Calculated
Absolute Lymphocytes Count	632	/cmm	1000-3000	Calculated
Absolute Monocytes Count	421	/cmm	200-1000	Calculated
Mentzer Index	19			
Peripheral Blood Picture	:			

Red blood cells are microcytic hypochromic with anisocytosis+. WBCs show neutrophilic leucocytosis. Platelets are adequate. No immature cells or parasite seen.



[Checked By]



DR. NISHANT SHARMA
PATHOLOGIST

DR. SHADAB
PATHOLOGIST

Dr. Aditi D Agarwal
DR. ADITI D AGARWAL
PATHOLOGIST

Patient Name : Ms.KANEEZ FATIMA	Visit No : CHA250042802
Age/Gender : 84 Y/F	Registration ON : 10/Mar/2025 10:16AM
Lab No : 10140097	Sample Collected ON : 10/Mar/2025 10:19AM
Referred By : Dr.ATUL CHAND RASTOGI	Sample Received ON : 10/Mar/2025 10:28AM
Refer Lab/Hosp : CHARAK NA	Report Generated ON : 10/Mar/2025 11:20AM
Doctor Advice : RANDOM,CREATININE,CBC (WHOLE BLOOD),CHEST PA	



Test Name	Result	Unit	Bio. Ref. Range	Method
BLOOD SUGAR RANDOM				
BLOOD SUGAR RANDOM	97.4	mg/dl	70 - 170	Hexokinase
SERUM CREATININE				
CREATININE	1.10	mg/dl	0.50 - 1.40	Alkaline picrate-kinetic

*** End Of Report ***



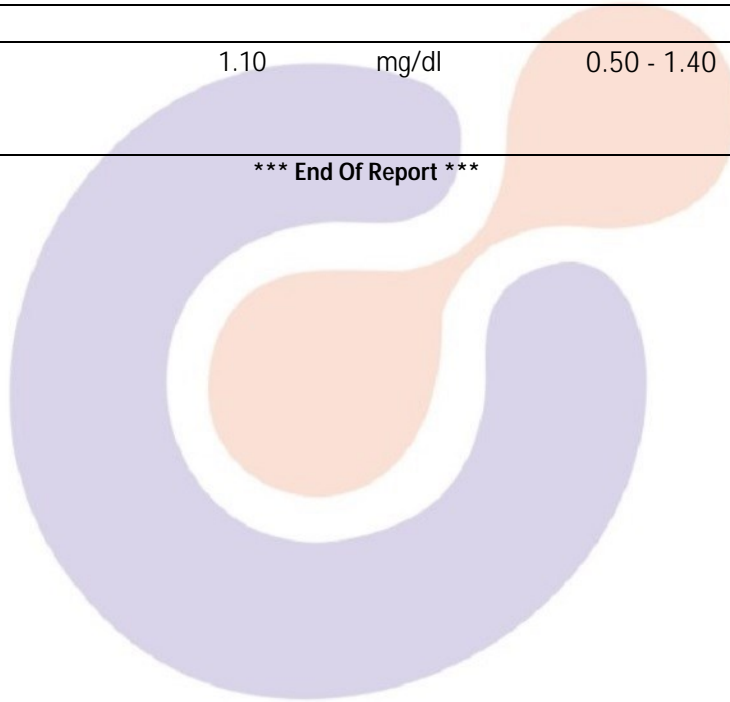

CHARAK



MC-2491

Print.Date/Time: 10-03-2025 14:27:16

*Patient Identity Has Not Been Verified. Not For Medicolegal



Sham

DR. NISHANT SHARMA
PATHOLOGIST

DR. SHADAB
PATHOLOGIST

Dr. SYED SAIF AHMAD
MD (MICROBIOLOGY)

Patient Name	: Ms.KANEEZ FATIMA	Visit No	: CHA250042802
Age/Gender	: 84 Y/F	Registration ON	: 10/Mar/2025 10:16AM
Lab No	: 10140097	Sample Collected ON	: 10/Mar/2025 10:16AM
Referred By	: Dr.ATUL CHAND RASTOGI	Sample Received ON	:
Refer Lab/Hosp	: CHARAK NA	Report Generated ON	: 10/Mar/2025 01:43PM

SKIAGRAM CHEST PA VIEW

- Pacemaker seen in left side chest.
- Broncho-vascular markings are prominent in both lung fields.
- Patchy parenchymal opacity is seen in left lower zone --? infective.
- Cardiac shadow is within normal limits.
- Left CP angle is not sharply defined.
- Soft tissue and bony cage are seen normally.
- Both domes of diaphragm are sharply defined.

Adv: Repeat X-ray after a course of antibiotics.

[DR. RAJESH KUMAR SHARMA, MD]

Transcribed by Gausiya

*** End Of Report ***

