

Patient Name	: Mr.BABU RAM YADAV	Visit No	: CHA250042803
Age/Gender	: 75 Y/M	Registration ON	: 10/Mar/2025 10:17AM
Lab No	: 10140098	Sample Collected ON	: 10/Mar/2025 10:17AM
Referred By	: Dr.AUTAR HOSPITAL	Sample Received ON	:
Refer Lab/Hosp	: CHARAK NA	Report Generated ON	: 10/Mar/2025 11:35AM

2D- ECHO & COLOR DOPPLER REPORT

1. MITRAL VALVE STUDY : MVOA - Normal (perimetry) cm2 (PHT)

Anterior Mitral Leaflet:

- (a) Motion: Normal (b) Thickness : Normal (c) DE : 1.9 cm.
(d) EF : 96 mm/sec (e) EPSS : 06 mm (f) Vegetation : -
(g) Calcium : -

Posterior mitral leaflet : Normal

- (a). Motion : Normal (b) Calcium: - (c) Vegetation : -
Valve Score : Mobility /4 Thickness /4 SVA /4
Calcium /4 Total /16

2. AORTIC VALVE STUDY

- (a) Aortic root : 3.7cms (b) Aortic Opening : 2.2cms (c) Closure: Central
(d) Calcium : - (e) Eccentricity Index : 1 (f) Vegetation : -
(g) Valve Structure : THICK

3. PULMONARY VALVE STUDY Normal

- (a) EF Slope : - (b) A Wave : + (c) MSN : -
(D) Thickness : (e) Others :

4. TRICUSPID VALVE : Normal

5. SEPTAL AORTIC CONTINUITY 6. AORTIC MITRAL CONTINUITY

- Left Atrium : 3.6 cms Clot : - Others :
Right Atrium : Normal Clot : - Others : -

Contd.....



Patient Name	: Mr.BABU RAM YADAV	Visit No	: CHA250042803
Age/Gender	: 75 Y/M	Registration ON	: 10/Mar/2025 10:17AM
Lab No	: 10140098	Sample Collected ON	: 10/Mar/2025 10:17AM
Referred By	: Dr.AUTAR HOSPITAL	Sample Received ON	:
Refer Lab/Hosp	: CHARAK NA	Report Generated ON	: 10/Mar/2025 11:35AM

VENTRICLES

RIGHT VENTRICLE : Normal

RVD (D)
RVOT

LEFT VENTRICLE :

LVIVS (D) 1.3 cm (s) 1.6cm

Motion : normal

LVPW (D) 1.3cm (s) 2.1 cm

Motion : Normal

LVID (D) 4.7 cm (s) 3.1cm

Ejection Fraction :62%

Fractional Shortening : 33 %

TOMOGRAPHIC VIEWS

Parasternal Long axis view :

CONCENTRIC LVH
GOOD LV CONTRACTILITY.

Short axis view

Aortic valve level :

AOV - THICK
PV - NORMAL
TV - NORMAL

Mitral valve level :

MV - NORMAL

Papillary Muscle Level :

NO RWMA

Apical 4 chamber View :

No LV CLOT



Patient Name	: Mr. BABU RAM YADAV	Visit No	: CHA250042803
Age/Gender	: 75 Y/M	Registration ON	: 10/Mar/2025 10:17AM
Lab No	: 10140098	Sample Collected ON	: 10/Mar/2025 10:17AM
Referred By	: Dr. AUTAR HOSPITAL	Sample Received ON	:
Refer Lab/Hosp	: CHARAK NA	Report Generated ON	: 10/Mar/2025 11:35AM

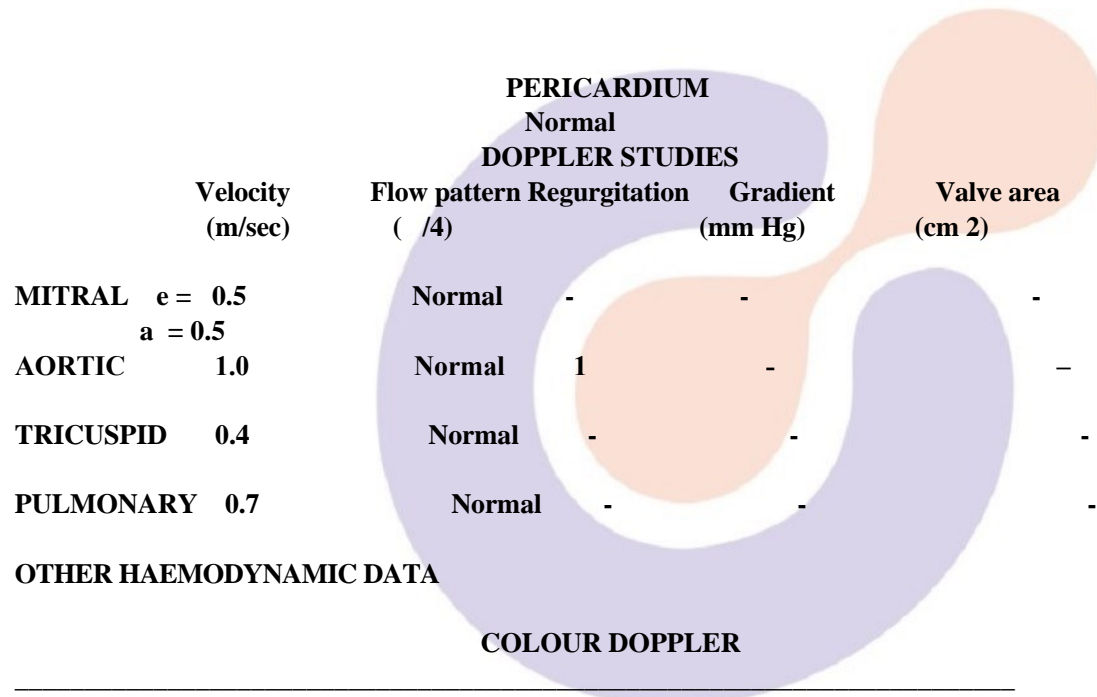

GR I/IV AR

CONCLUSIONS :

- CONCENTRIC LVH
- GOOD LV SYSTOLIC FUNCTION
- LVEF = 62 %
- NO RWMA
- MILD AR ; THICK AOV
- NO CLOT / VEGETATION
- NO PERICARDIAL EFFUSION

DR. PANKAJ RASTOGI, MD,DM

*** End Of Report ***

