

Patient Name : Ms. ISHRAT HASAN
Age/Gender : 45 Y O M O D /F
Lab No : 10140533
Referred By : Dr.MCF RAEBARELI
Refer Lab/Hosp : MCF RAIBARELI
Doctor Advice : CREATININE,CT WHOLE ABDOMEN

Visit No : CHA250043238
Registration ON : 10/Mar/2025 03:56PM
Sample Collected ON : 10/Mar/2025 03:59PM
Sample Received ON : 10/Mar/2025 04:11PM
Report Generated ON : 10/Mar/2025 04:53PM



Test Name	Result	Unit	Bio. Ref. Range	Method
SERUM CREATININE				
CREATININE	1.00	mg/dl	0.50 - 1.40	Alkaline picrate-kinetic

*** End Of Report ***



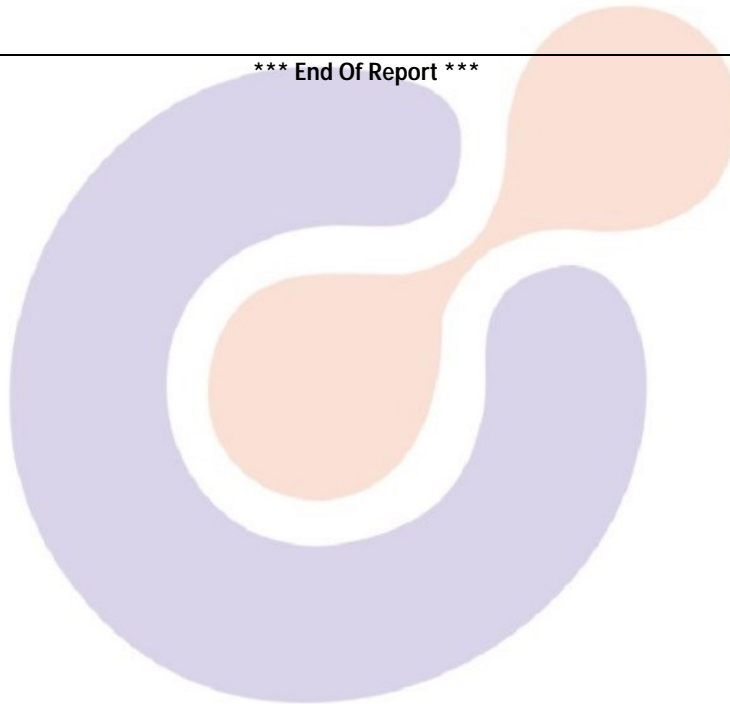

CHARAK



MC-2491

Print.Date/Time: 10-03-2025 18:55:22

*Patient Identity Has Not Been Verified. Not For Medicolegal

[Checked By]



DR. NISHANT SHARMA
PATHOLOGIST

DR. SHADAB
PATHOLOGIST

Aditi D Agarwal
DR. ADITI D AGARWAL
PATHOLOGIST

Patient Name	: Ms. ISHRAT HASAN	Visit No	: CHA250043238
Age/Gender	: 45 Y O M O D /F	Registration ON	: 10/Mar/2025 03:56PM
Lab No	: 10140533	Sample Collected ON	: 10/Mar/2025 03:56PM
Referred By	: Dr.MCF RAEBARELI	Sample Received ON	:
Refer Lab/Hosp	: MCF RAIBARELI	Report Generated ON	: 10/Mar/2025 06:21PM

CECT STUDY OF WHOLE ABDOMEN

- **Liver** is **enlarged in size measures 192 mm** and shows normal density of parenchyma. No intrahepatic biliary radicle dilatation is seen. No space occupying lesion is seen. Hepatic veins and IVC are seen normally.
- **Gall bladder** is **contracted. (CT is not modality of choice for biliary and gall bladder calculi, USG is advised for the same).**
- **CBD** is normal at porta. No obstructive lesion is seen.
- **Portal vein** Portal vein is normal at porta.
- **Pancreas** is normal in size and shows homogenous density of parenchyma. PD is not dilated. No parenchymal calcification is seen. No peripancreatic collection is seen.
- **Spleen** is **enlarged in size measures 170 mm** and shows homogenous density of parenchyma. No SOL is seen.
- **Both Kidneys** are normal in size and position. No hydronephrosis is seen. No calculus is seen. **Bosniak type I cortical cyst measuring approx. 11 x 10 mm is seen at upper pole of left kidney. Bilateral kidneys show slightly lobulated outline with areas of contour depression and parenchymal thinning – likely scars.**
- **Both** ureters are normal in course and calibre.
- **Few subcentimetric to centimetric retroperitoneal & mesenteric lymphnodes are seen with the largest measuring approx. 10 mm in MSAD seen at left para-aortic region.**
- No ascites is seen.
- **Urinary Bladder** is normal in contour with normal lumen. No calculus or mass lesion is seen. UB walls are not thickened.
- **Uterus** is grossly normal for age.
- **A well defined hypodense cystic lesion measuring approx. 14 x 17 mm is seen in left ovary - ? Follicular ?? Nature.**
- No free fluid is seen in Cul-de-Sac.
- *Degenerative changes are seen in visualized parts of spine.*

IMPRESSION:

- **HEPATO-SPLENOMEGALY.**
- **INTRA-ABDOMINAL LYMPHNODES AS DESCRIBED - ? REACTIVE / ?? SIGNIFICANCE.**
- **LEFT RENAL CORTICAL CYST (BOSNIAK TYPE I).**

Clinical correlation is necessary.

(DR. JAYENDRA KUMAR, MD)

Transcribed by Rachna

*** End Of Report ***

