Patient Name : Dr.DANISH	Visit No : CHA250043475
Age/Gender : 38 Y/M	Registration ON : 10/Mar/2025 10:50PM
Lab No : 10140770	Sample Collected ON : 10/Mar/2025 10:51PM
Referred By : Dr.EDEN HOSPITAL TRAUMA CARE	Sample Received ON : 10/Mar/2025 11:03PM
Refer Lab/Hosp : CHARAK NA	Report Generated ON : 11/Mar/2025 12:24AM
Doctor Advice : CBC (WHOLE BLOOD),SERUM IGE,CHEST PA	



Test Name	Result	Unit	Bio. Ref. Range	Method
SERUM IGE				
SERUM IGE	469		0.10 - 100	CLIA

Age group	Value (IU/ml)
Neonates	0.1 - 1.5
Infants in first year of life	0.1 - 15.0
Children aged 1-5 Years	0.1 - 60.0
Children aged 6-9 Years	0.1 - 90.0
Children aged 10-15 Years	0.1 - 200.0
Adults	0.1 - 100.0



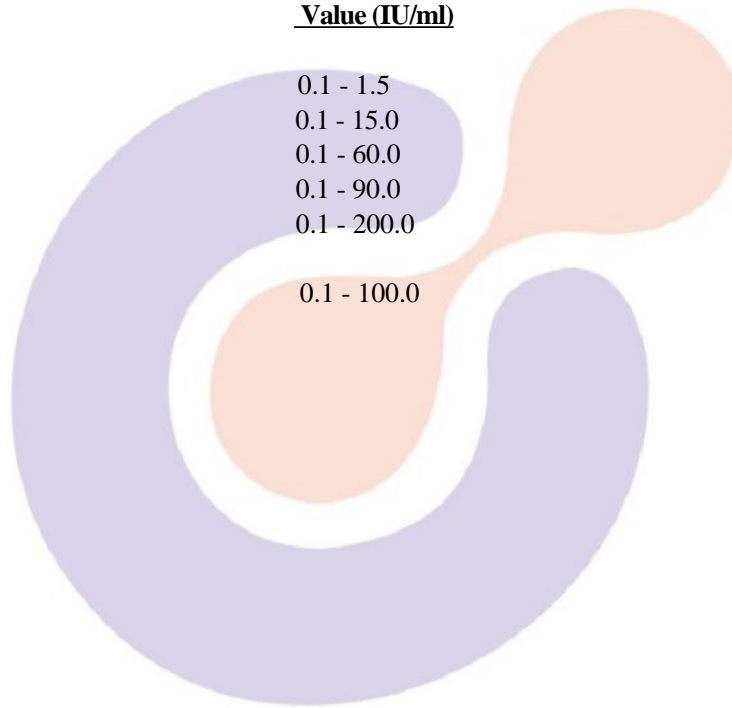

CHARAK

[Checked By]

Print.Date/Time: 11-03-2025 13:00:29

*Patient Identity Has Not Been Verified. Not For Medicolegal



DR. NISHANT SHARMA DR. SHADAB Dr. SYED SAIF AHMAD
PATHOLOGIST PATHOLOGIST MD (MICROBIOLOGY)

Patient Name : Dr.DANISH	Visit No : CHA250043475
Age/Gender : 38 Y/M	Registration ON : 10/Mar/2025 10:50PM
Lab No : 10140770	Sample Collected ON : 10/Mar/2025 10:51PM
Referred By : Dr.EDEN HOSPITAL TRAUMA CARE	Sample Received ON : 10/Mar/2025 10:55PM
Refer Lab/Hosp : CHARAK NA	Report Generated ON : 11/Mar/2025 10:47AM
Doctor Advice : CBC (WHOLE BLOOD),SERUM IGE,CHEST PA	



Test Name	Result	Unit	Bio. Ref. Range	Method
CBC (COMPLETE BLOOD COUNT)				
Hb	12.0	g/dl	12 - 15	Non Cyanide
R.B.C. COUNT	4.10	mil/cmm	3.8 - 4.8	Electrical Impedence
PCV	37.1	%	36 - 45	Pulse height detection
MCV	90.0	fL	80 - 96	calculated
MCH	29.1	pg	27 - 33	Calculated
MCHC	32.3	g/dL	30 - 36	Calculated
RDW	12.4	%	11 - 15	RBC histogram derivation
RETIC	1.0 %	%	0.5 - 2.5	Microscopy
TOTAL LEUCOCYTES COUNT	6790	/cmm	4000 - 10000	Flocytometry
DIFFERENTIAL LEUCOCYTE COUNT				
NEUTROPHIL	48	%	40 - 75	Flowcytometry
LYMPHOCYTES	40	%	25 - 45	Flowcytometry
EOSINOPHIL	9	%	1 - 6	Flowcytometry
MONOCYTE	3	%	2 - 10	Flowcytometry
BASOPHIL	0	%	00 - 01	Flowcytometry
PLATELET COUNT	122,000	/cmm	150000 - 450000	Elect Imped..
PLATELET COUNT (MANUAL)	160,000	/cmm	150000 - 450000	Microscopy .
Absolute Neutrophils Count	3,259	/cmm	2000 - 7000	Calculated
Absolute Lymphocytes Count	2,716	/cmm	1000-3000	Calculated
Absolute Eosinophils Count	611	/cmm	20-500	Calculated
Absolute Monocytes Count	204	/cmm	200-1000	Calculated
Mentzer Index	22			
Peripheral Blood Picture	:			

Red blood cells are normocytic normochromic. Platelets are adequate. No immature cells or parasite seen.

*** End Of Report ***



[Checked By]



Sham

DR. NISHANT SHARMA DR. SHADAB Dr. SYED SAIF AHMAD
PATHOLOGIST PATHOLOGIST MD (MICROBIOLOGY)

Patient Name	: Dr.DANISH	Visit No	: CHA250043475
Age/Gender	: 38 Y/M	Registration ON	: 10/Mar/2025 10:50PM
Lab No	: 10140770	Sample Collected ON	: 10/Mar/2025 10:50PM
Referred By	: Dr.EDEN HOSPITAL TRAUMA CARE	Sample Received ON	:
Refer Lab/Hosp	: CHARAK NA	Report Generated ON	: 11/Mar/2025 10:17AM

SKIAGRAM CHEST PA VIEW

- Both lung fields are clear.
- Bilateral hilar shadows are prominent.
- Cardiac shadow is within normal limits.
- Both CP angles are clear.
- Soft tissue and bony cage are seen normally.
- Both domes of diaphragm are sharply defined.

IMPRESSION:

- NO ACTIVE LUNG PARENCHYMAL LESION IS DISCERNIBLE.

Clinical correlation is necessary.

[DR. JAYENDRA KUMAR, MD]

TRANSCRIBED BY: ANUP

*** End Of Report ***

