

Patient Name : Mr. AMIT KUMAR JAISWAL
Age/Gender : 34 Y/M
Lab No : 10140858
Referred By : Dr. RML
Refer Lab/Hosp : CGHS (DEBIT)
Doctor Advice : CT WHOLE ABDOMEN, CREATININE

Visit No : CHA250043563
Registration ON : 11/Mar/2025 09:31AM
Sample Collected ON : 11/Mar/2025 09:34AM
Sample Received ON : 11/Mar/2025 09:44AM
Report Generated ON : 11/Mar/2025 10:58AM



Test Name	Result	Unit	Bio. Ref. Range	Method
SERUM CREATININE				
CREATININE	1.10	mg/dl	0.50 - 1.40	Alkaline picrate-kinetic

*** End Of Report ***



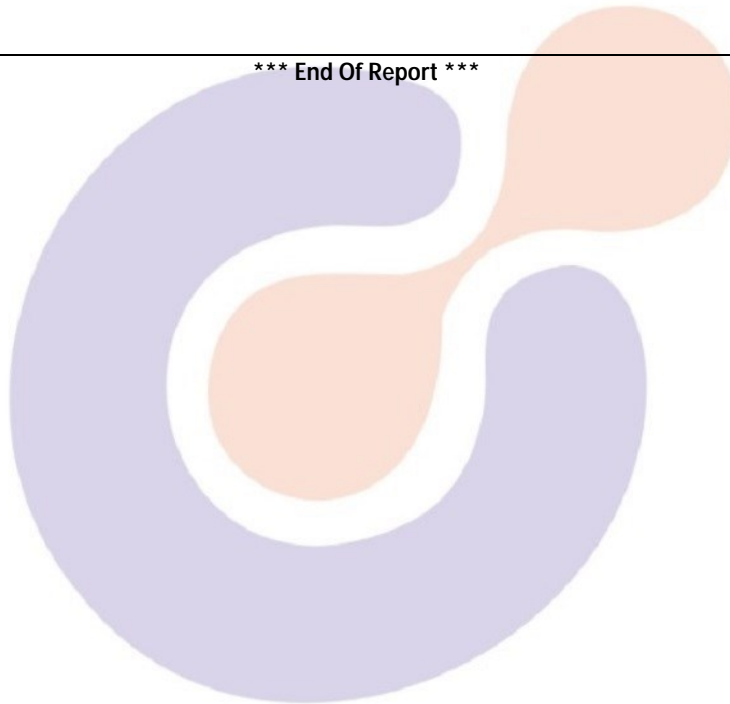

CHARAK



MC-2491

Print.Date/Time: 11-03-2025 14:14:15

*Patient Identity Has Not Been Verified. Not For Medicolegal



Sham

DR. NISHANT SHARMA
PATHOLOGIST

DR. SHADAB
PATHOLOGIST

Dr. SYED SAIF AHMAD
MD (MICROBIOLOGY)

Patient Name : Mr.AMIT KUMAR JAISWAL Visit No : CHA250043563
Age/Gender : 34 Y/M Registration ON : 11/Mar/2025 09:31AM
Lab No : 10140858 Sample Collected ON : 11/Mar/2025 09:31AM
Referred By : Dr.RML Sample Received ON :
Refer Lab/Hosp : CGHS (DEBIT) Report Generated ON : 11/Mar/2025 01:30PM

CECT STUDY OF WHOLE ABDOMEN

CT STUDY PERFORMED BEFORE AND AFTER INJECTING [INTRAVENOUS] 60ML OF NON IONIC CONTRAST MEDIA AND ORAL ADMINISTRATION OF 20ML CONTRAST MEDIA DILUTED WITH WATER

- **Liver** is enlarged in size [span 169mm] , and shows normal density of parenchyma. No intrahepatic biliary radicle dilatation is seen. No space occupying lesion is seen. Hepatic veins and IVC are seen normally.
- **Gall bladder** is normal in size and shows normal lumen. No mass lesion is seen. GB walls are not thickened. (CT is not modality of choice for biliary and gall bladder calculi, USG is advised for the same).
- **CBD** is normal at porta. No obstructive lesion is seen.
- **Portal vein** Portal vein is normal at porta.
- **Pancreas** is normal in size and shows homogenous density of parenchyma. PD is not dilated. No parenchymal calcification is seen. No peripancreatic collection is seen.
- **Spleen** is enlarged in size [span 129mm] and shows homogenous density of parenchyma. No SOL is seen.
- **Both Kidneys** are normal in size and position. No hydronephrosis is seen. No calculus or mass lesion is seen.
- **Both Ureters** are normal in course and caliber.
- No retroperitoneal adenopathy is seen.
- No ascites is seen.
- **Urinary Bladder** is normal in contour with normal lumen. No calculus or mass lesion is seen. UB walls are not thickened
- Bilateral seminal vesicles appear normal.
- **Prostate** is normal in size and shows normal density of parenchyma. No mass lesion is seen.



Patient Name	: Mr.AMIT KUMAR JAISWAL	Visit No	: CHA250043563
Age/Gender	: 34 Y/M	Registration ON	: 11/Mar/2025 09:31AM
Lab No	: 10140858	Sample Collected ON	: 11/Mar/2025 09:31AM
Referred By	: Dr.RML	Sample Received ON	:
Refer Lab/Hosp	: CGHS (DEBIT)	Report Generated ON	: 11/Mar/2025 01:30PM

- Opacified bowel loops are seen normally. No abnormally thickened / edematous bowel loop is seen. No collection is seen. No bowel origin mass lesion is seen. I.C junction is normal .
- Post operative changes are seen in parieties in anterior abdominal wall in periumbilical region in midline and in left anterior lumbar region . No evidence of any collection is seen in parieties .No focal soft tissue defect or herniation of intra-abdominal contents is seen .

OPINION:

MILD HEPATO-SPLENOMEGALY .

POST OPERATIVE CHANGES SOFT TISSUE IN PARIETIES IN ANTERIOR ABDOMINAL WALL IN PERIUMBILICAL REGION IN MIDLINE AND IN LEFT ANTERIOR LUMBAR REGION

Clinical correlation is necessary.

[DR. RAJESH KUMAR SHARMA, MD]

transcribed by: anup

*** End Of Report ***

