

Patient Name : Ms.JAFEE	Visit No : CHA250043573
Age/Gender : 58 Y/F	Registration ON : 11/Mar/2025 09:39AM
Lab No : 10140868	Sample Collected ON : 11/Mar/2025 09:42AM
Referred By : Dr.NIRUPAM PRAKASH	Sample Received ON : 11/Mar/2025 09:52AM
Refer Lab/Hosp : CGHS (DEBIT)	Report Generated ON : 11/Mar/2025 11:14AM
Doctor Advice : USG WHOLE ABDOMEN,CHEST PA,ECG,URINE C/S,URINE COM. EXMAMINATION,MP,TYPHOID IGM,URIC ACID,LFT,KIDNEY FUNCTION TEST - I,CBC+ESR	



Test Name	Result	Unit	Bio. Ref. Range	Method
CBC+ESR (COMPLETE BLOOD COUNT)				
Erythrocyte Sedimentation Rate ESR	30.00		0 - 20	Westergreen



CHARAK

[Checked By]

Print.Date/Time: 11-03-2025 14:49:37

*Patient Identity Has Not Been Verified. Not For Medicolegal



Sharma

DR. NISHANT SHARMA DR. SHADAB Dr. SYED SAIF AHMAD
PATHOLOGIST PATHOLOGIST MD (MICROBIOLOGY)

Patient Name : Ms.JAFEE	Visit No : CHA250043573
Age/Gender : 58 Y/F	Registration ON : 11/Mar/2025 09:39AM
Lab No : 10140868	Sample Collected ON : 11/Mar/2025 09:42AM
Referred By : Dr.NIRUPAM PRAKASH	Sample Received ON : 11/Mar/2025 09:54AM
Refer Lab/Hosp : CGHS (DEBIT)	Report Generated ON : 11/Mar/2025 10:58AM
Doctor Advice : USG WHOLE ABDOMEN,CHEST PA,ECG,URINE C/S,URINE COM. EXMAMINATION,MP,TYPHOID IGM,URIC ACID,LFT,KIDNEY FUNCTION TEST - I,CBC+ESR	



Test Name	Result	Unit	Bio. Ref. Range	Method
MALARIAL PARASITE (MP)				
MALARIAL PARASITE (MP)	Negative		NEGATIVE	
URIC ACID				
Sample Type : SERUM				
SERUM URIC ACID	6.1	mg/dL	2.40 - 5.70	Uricase,Colorimetric



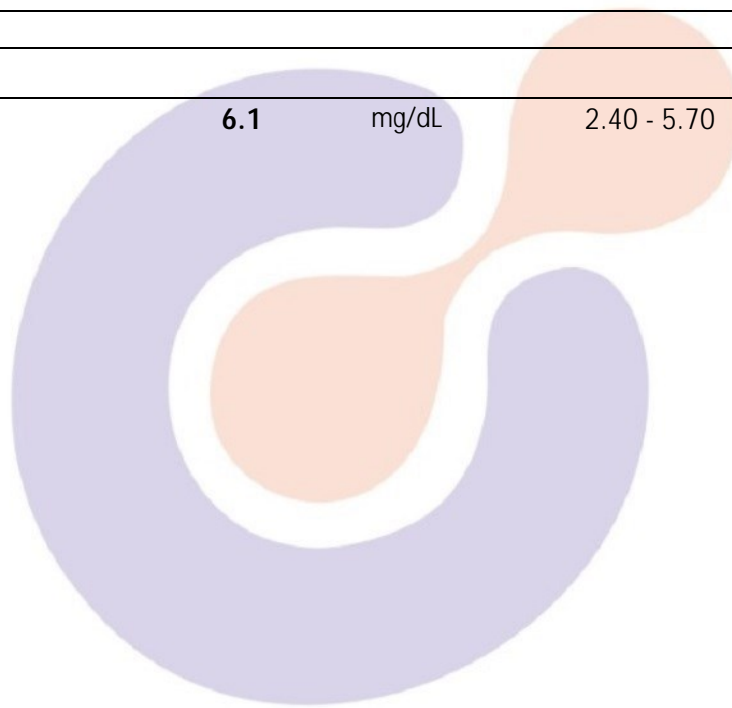

CHARAK

[Checked By]

Print.Date/Time: 11-03-2025 14:49:39

*Patient Identity Has Not Been Verified. Not For Medicolegal



Sharma

DR. NISHANT SHARMA DR. SHADAB Dr. SYED SAIF AHMAD
PATHOLOGIST PATHOLOGIST MD (MICROBIOLOGY)

Patient Name : Ms.JAFEE	Visit No : CHA250043573
Age/Gender : 58 Y/F	Registration ON : 11/Mar/2025 09:39AM
Lab No : 10140868	Sample Collected ON : 11/Mar/2025 09:42AM
Referred By : Dr.NIRUPAM PRAKASH	Sample Received ON : 11/Mar/2025 09:54AM
Refer Lab/Hosp : CGHS (DEBIT)	Report Generated ON : 11/Mar/2025 12:00PM
Doctor Advice : USG WHOLE ABDOMEN,CHEST PA,ECG,URINE C/S,URINE COM. EXMAMINATION,MP,TYPHOID IGM,URIC ACID,LFT,KIDNEY FUNCTION TEST - I,CBC+ESR	



Test Name	Result	Unit	Bio. Ref. Range	Method
TYPHOID IGM	Negative		NEGATIVE	



[Checked By]

Print.Date/Time: 11-03-2025 14:49:41

*Patient Identity Has Not Been Verified. Not For Medicolegal

Sharma

DR. NISHANT SHARMA DR. SHADAB Dr. SYED SAIF AHMAD
PATHOLOGIST PATHOLOGIST MD (MICROBIOLOGY)

Patient Name : Ms.JAFEE	Visit No : CHA250043573
Age/Gender : 58 Y/F	Registration ON : 11/Mar/2025 09:39AM
Lab No : 10140868	Sample Collected ON : 11/Mar/2025 09:42AM
Referred By : Dr.NIRUPAM PRAKASH	Sample Received ON : 11/Mar/2025 09:42AM
Refer Lab/Hosp : CGHS (DEBIT)	Report Generated ON : 11/Mar/2025 02:09PM
Doctor Advice : USG WHOLE ABDOMEN,CHEST PA,ECG,URINE C/S,URINE COM. EXMAMINATION,MP,TYPHOID IGM,URIC ACID,LFT,KIDNEY FUNCTION TEST - I,CBC+ESR	



Test Name	Result	Unit	Bio. Ref. Range	Method
-----------	--------	------	-----------------	--------

URINE EXAMINATION REPORT

Colour-U	Light yellow		Light Yellow	
Appearance (Urine)	CLEAR		Clear	
Specific Gravity	1.005		1.005 - 1.025	
pH-Urine	Acidic (6.0)		4.5 - 8.0	
PROTEIN	Absent	mg/dl	ABSENT	Dipstick
Glucose	Absent			
Ketones	Absent		Absent	
Bilirubin-U	Absent		Absent	
Blood-U	Absent		Absent	
Urobilinogen-U	0.20	EU/dL	0.2 - 1.0	
Leukocytes-U	Absent		Absent	
NITRITE	Absent		Absent	
MICROSCOPIC EXAMINATION				
Pus cells / hpf	Occasional	/hpf	< 5/hpf	
Epithelial Cells	Occasional	/hpf	0 - 5	
RBC / hpf	Nil		< 3/hpf	

CHARAK

[Checked By]

Print.Date/Time: 11-03-2025 14:49:45

*Patient Identity Has Not Been Verified. Not For Medicolegal



Sharma

DR. NISHANT SHARMA DR. SHADAB Dr. SYED SAIF AHMAD
PATHOLOGIST PATHOLOGIST MD (MICROBIOLOGY)

Patient Name : Ms.JAFEE	Visit No : CHA250043573
Age/Gender : 58 Y/F	Registration ON : 11/Mar/2025 09:39AM
Lab No : 10140868	Sample Collected ON : 11/Mar/2025 09:42AM
Referred By : Dr.NIRUPAM PRAKASH	Sample Received ON : 11/Mar/2025 09:52AM
Refer Lab/Hosp : CGHS (DEBIT)	Report Generated ON : 11/Mar/2025 11:14AM
Doctor Advice : USG WHOLE ABDOMEN,CHEST PA,ECG,URINE C/S,URINE COM. EXMAMINATION,MP,TYPHOID IGM,URIC ACID,LFT,KIDNEY FUNCTION TEST - I,CBC+ESR	



Test Name	Result	Unit	Bio. Ref. Range	Method
CBC+ESR (COMPLETE BLOOD COUNT)				
Hb	11.8	g/dl	12 - 15	Non Cyanide
R.B.C. COUNT	4.10	mil/cmm	3.8 - 4.8	Electrical Impedence
PCV	36.3	%	36 - 45	Pulse hieght detection
MCV	88.5	fL	80 - 96	calculated
MCH	28.8	pg	27 - 33	Calculated
MCHC	32.5	g/dL	30 - 36	Calculated
RDW	14.4	%	11 - 15	RBC histogram derivation
RETIC	0.9 %	%	0.5 - 2.5	Microscopy
TOTAL LEUCOCYTES COUNT	7100	/cmm	4000 - 10000	Flocytrometry
DIFFERENTIAL LEUCOCYTE COUNT				
NEUTROPHIL	52	%	40 - 75	Flowcytometry
LYMPHOCYTE	43	%	20-40	Flowcytometry
EOSINOPHIL	2	%	1 - 6	Flowcytometry
MONOCYTE	3	%	2 - 10	Flowcytometry
BASOPHIL	0	%	00 - 01	Flowcytometry
PLATELET COUNT	219,000	/cmm	150000 - 450000	Elect Imped..
PLATELET COUNT (MANUAL)	219000	/cmm	150000 - 450000	Microscopy .
Mentzer Index	22			
Peripheral Blood Picture	:			

Red blood cells are normocytic normochromic. Platelets are adequate. No immature cells or parasite seen.



[Checked By]



Sham

DR. NISHANT SHARMA DR. SHADAB Dr. SYED SAIF AHMAD
PATHOLOGIST PATHOLOGIST MD (MICROBIOLOGY)

Patient Name : Ms.JAFEE	Visit No : CHA250043573
Age/Gender : 58 Y/F	Registration ON : 11/Mar/2025 09:39AM
Lab No : 10140868	Sample Collected ON : 11/Mar/2025 09:42AM
Referred By : Dr.NIRUPAM PRAKASH	Sample Received ON : 11/Mar/2025 09:54AM
Refer Lab/Hosp : CGHS (DEBIT)	Report Generated ON : 11/Mar/2025 12:00PM
Doctor Advice : USG WHOLE ABDOMEN,CHEST PA,ECG,URINE C/S,URINE COM. EXMAMINATION,MP,TYPHOID IGM,URIC ACID,LFT,KIDNEY FUNCTION TEST - I,CBC+ESR	



Test Name	Result	Unit	Bio. Ref. Range	Method
LIVER FUNCTION TEST				
TOTAL BILIRUBIN	0.64	mg/dl	0.4 - 1.1	Diazonium Ion
CONJUGATED (D. Bilirubin)	0.10	mg/dL	0.00-0.30	Diazotization
UNCONJUGATED (I.D. Bilirubin)	0.54	mg/dL	0.1 - 1.0	Calculated
ALK PHOS	95.00	U/L	30 - 120	PNPP, AMP Buffer
SGPT	35.0	U/L	5 - 40	UV without P5P
SGOT	34.0	U/L	5 - 40	UV without P5P

KIDNEY FUNCTION TEST - I

Sample Type : SERUM

BLOOD UREA	36.30	mg/dl	15 - 45	Urease, UV, Serum
CREATININE	0.60	mg/dl	0.50 - 1.40	Alkaline picrate-kinetic
SODIUM Serum	136.0	MEq/L	135 - 155	ISE Direct
POTASSIUM Serum	4.5	MEq/L	3.5 - 5.5	ISE Direct

*** End Of Report ***

CHARAK



[Checked By]



Sham

DR. NISHANT SHARMA DR. SHADAB Dr. SYED SAIF AHMAD
PATHOLOGIST PATHOLOGIST MD (MICROBIOLOGY)

Patient Name : Ms.JAFEE Visit No : CHA250043573
Age/Gender : 58 Y/F Registration ON : 11/Mar/2025 09:39AM
Lab No : 10140868 Sample Collected ON : 11/Mar/2025 09:39AM
Referred By : Dr.NIRUPAM PRAKASH Sample Received ON :
Refer Lab/Hosp : CGHS (DEBIT) Report Generated ON : 11/Mar/2025 12:51PM

ECG -REPORT

RATE : 62 bpm

* RHYTHM : Normal

* P wave : Normal

* PR interval : Normal

* QRS Axis : Normal

Duration : Normal

Configuration : Normal

* ST-T Changes : None

* QT interval :

* QTc interval : Sec.

* Other :

OPINION: ECG WITH IN NORMAL LIMITS

(FINDING TO BE CORRELATED CLINICALLY)

[DR. PANKAJ RASTOGI, MD, DM]



Patient Name : Ms.JAFEE Visit No : CHA250043573
Age/Gender : 58 Y/F Registration ON : 11/Mar/2025 09:39AM
Lab No : 10140868 Sample Collected ON : 11/Mar/2025 09:39AM
Referred By : Dr.NIRUPAM PRAKASH Sample Received ON :
Refer Lab/Hosp : CGHS (DEBIT) Report Generated ON : 11/Mar/2025 11:59AM

ULTRASOUND STUDY OF WHOLE ABDOMEN

- **Liver** is mildly enlarged in size (~161mm) and shows increased echotexture of liver parenchyma. An ill defined rounded hypoechoic lesion of size approx 41 x 40 x 38mm with volume 33cc is seen in right lobe of liver. No intrahepatic biliary radicle dilatation is seen. Hepatic veins and IVC are seen normally.
- **Gall bladder** is normal in size and shows anechoic lumen. No calculus / mass lesion is seen. GB walls are not thickened.
- **CBD** is normal at porta. No obstructive lesion is seen.
- **Portal vein** Portal vein is normal at porta.
- **Pancreas** is normal in size and shows homogenous echotexture of parenchyma. PD is not dilated. No parenchymal calcification is seen. No peripancreatic collection is seen.
- **Spleen** is normal in size and shows homogenous echotexture of parenchyma. No SOL is seen.
- No retroperitoneal adenopathy is seen.
- No ascites is seen.
- **Both kidneys** are normal in size and position. No hydronephrosis is seen. No calculus or mass lesion is seen. Cortico-medullary differentiation is well maintained. Parenchymal thickness is normal. No scarring is seen. Right kidney measures 100 x 43 mm in size. Left kidney measures 97 x 46 mm in size.
- **Ureters** Both ureters are not dilated. UVJ are seen normally.
- **Urinary bladder** is normal in contour with anechoic lumen. No calculus or mass lesion is seen. UB walls are not thickened.
- **Uterus** is not visualized (post operative).
- No adnexal mass lesion is seen.

OPINION:

- MILD HEPATOMEGALY WITH FATTY INFILTRATION OF LIVER GRADE-I.
- AN ILL DEFINED ROUNDED HYPOECHOIC LESION IN RIGHT LOBE OF LIVER - ? NATURE / ? HYDATID CYST INACTIVE PHASE / OLD HEALED HEPATIC ABSCESS.

Clinical correlation is necessary.

[DR. R. K. SINGH, MD]

Transcribed by Gausiya



Patient Name : Ms.JAFEE Visit No : CHA250043573
Age/Gender : 58 Y/F Registration ON : 11/Mar/2025 09:39AM
Lab No : 10140868 Sample Collected ON : 11/Mar/2025 09:39AM
Referred By : Dr.NIRUPAM PRAKASH Sample Received ON :
Refer Lab/Hosp : CGHS (DEBIT) Report Generated ON : 11/Mar/2025 12:43PM

SKIAGRAM CHEST PA VIEW

- Both lung fields are clear.
- Cardiomegaly is present.
- Both CP angles are clear.
- Soft tissue and bony cage are seen normally.
- Both domes of diaphragm are sharply defined.

OPINION

- **CARDIOMEGALY.**

Clinical correlation and Cardiac evaluation is needed.

[DR. RAJESH KUMAR SHARMA, MD]

Transcribed by Gausiya

*** End Of Report ***

