

Patient Name : Ms. SHAMIM Visit No : CHA250043577  
Age/Gender : 60 Y/F Registration ON : 11/Mar/2025 09:42AM  
Lab No : 10140872 Sample Collected ON : 11/Mar/2025 09:45AM  
Referred By : Dr. AVADH KAPOOR Sample Received ON : 11/Mar/2025 09:54AM  
Refer Lab/Hosp : CHARAK NA Report Generated ON : 11/Mar/2025 10:59AM  
Doctor Advice : CT THORAX, CREATININE



| Test Name               | Result | Unit  | Bio. Ref. Range | Method                   |
|-------------------------|--------|-------|-----------------|--------------------------|
| <b>SERUM CREATININE</b> |        |       |                 |                          |
| CREATININE              | 1.80   | mg/dl | 0.50 - 1.40     | Alkaline picrate-kinetic |

FINDING CHECKED TWICE. PLEASE CORRELATE CLINICALLY

\*\*\* End Of Report \*\*\*



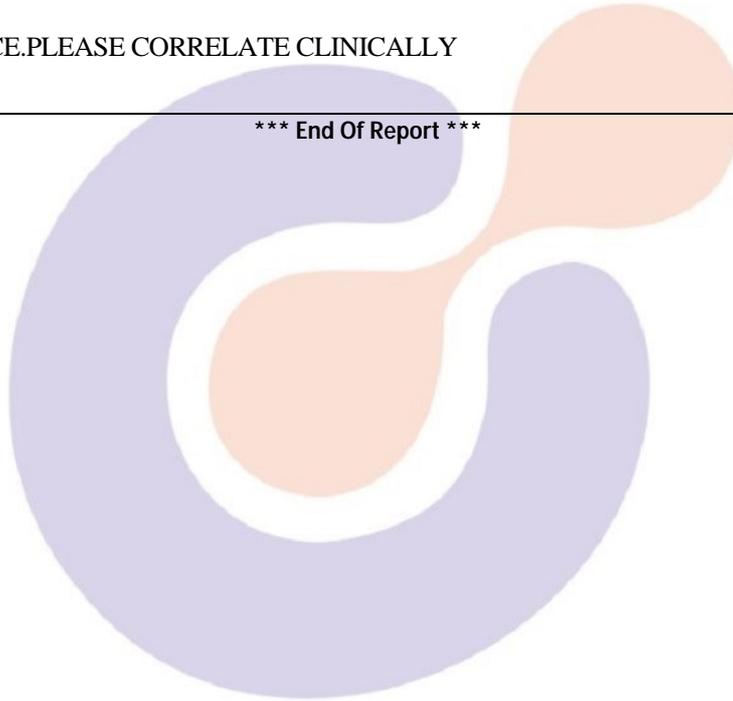

CHARAK



MC-2491

Print.Date/Time: 11-03-2025 14:33:28

\*Patient Identity Has Not Been Verified. Not For Medicolegal



*Sham*

DR. NISHANT SHARMA  
PATHOLOGIST

DR. SHADAB  
PATHOLOGIST

Dr. SYED SAIF AHMAD  
MD (MICROBIOLOGY)

|                |                   |                     |                       |
|----------------|-------------------|---------------------|-----------------------|
| Patient Name   | : Ms.SHAMIM       | Visit No            | : CHA250043577        |
| Age/Gender     | : 60 Y/F          | Registration ON     | : 11/Mar/2025 09:42AM |
| <b>Lab No</b>  | <b>: 10140872</b> | Sample Collected ON | : 11/Mar/2025 09:42AM |
| Referred By    | : Dr.AVADH KAPOOR | Sample Received ON  | :                     |
| Refer Lab/Hosp | : CHARAK NA       | Report Generated ON | : 11/Mar/2025 01:30PM |

**CT THORAX****CT STUDY OF THORAX PLAIN AND CONTRAST**

**CT study performed before and after injecting (intravenous) 60ml of non ionic contrast media.**

- Both lung fields are clear (except for calcified focus in left lower lobe) and show normal pulmonary architecture. No evidence of any parenchymal opacity, area of consolidation or any mass lesion is seen.
- No pleural effusion or pleural thickening is seen on either side.
- No mediastinal lymphadenopathy is seen.
- Trachea is central.
- Great vessels are seen normally.
- Heart size is minimally enlarged.
- Esophagus is seen normally.
- Visualized liver shows fatty changes with subtle infiltrating space occupying lesion in left lobe & caudate lobe with another space occupying lesion in right lobe.
- Dorsal spine shows degenerative changes.
- Soft tissues are seen normally.
- Incidentally: Moderate ascites is seen with peritoneal & omental thickening and nodules.\_\_

**OPINION:**

- **BORDERLINE CARDIOMEGALY.**
- **NO PULMONARY, PLEURAL OR MEDIASTINAL ABNORMALITY DETECTED.**
- **MODERATE ASCITES WITH PERITONEAL & OMENTAL THICKENING AND NODULES.**
- **FATTY INFILTRATION OF LIVER WITH LIVER SPACE OCCUPYING LESIONS.**

**ADV: TRIPLE PHASE CECT ABDOMEN**

**Clinical correlation is necessary.**

**[DR. RAJESH KUMAR SHARMA, MD]**



---

|                |                   |                     |                       |
|----------------|-------------------|---------------------|-----------------------|
| Patient Name   | : Ms.SHAMIM       | Visit No            | : CHA250043577        |
| Age/Gender     | : 60 Y/F          | Registration ON     | : 11/Mar/2025 09:42AM |
| <b>Lab No</b>  | <b>: 10140872</b> | Sample Collected ON | : 11/Mar/2025 09:42AM |
| Referred By    | : Dr.AVADH KAPOOR | Sample Received ON  | :                     |
| Refer Lab/Hosp | : CHARAK NA       | Report Generated ON | : 11/Mar/2025 01:30PM |

---

---

\*\*\* End Of Report \*\*\*

