Patient Name : Ms.BUSHRA	Visit No : CHA250044614
Age/Gender : 20 Y/F	Registration ON : 12/Mar/2025 01:20PM
<b>Lab No : 10141909</b>	Sample Collected ON : 12/Mar/2025 01:22PM
Referred By : SELF	Sample Received ON : 12/Mar/2025 01:42PM
Refer Lab/Hosp : CHARAK NA	Report Generated ON : 12/Mar/2025 03:52PM
Doctor Advice : WIDAL,CBC (WHOLE BLOOD)	



Test Name	Result	Unit	Bio. Ref. Range	Method
<b>WIDAL</b>				
<b>Sample Type : SERUM</b>				

SALMONELLA TYPHI O	1/40
SALMONELLA TYPHI H	1/40
NOTE:	Negative



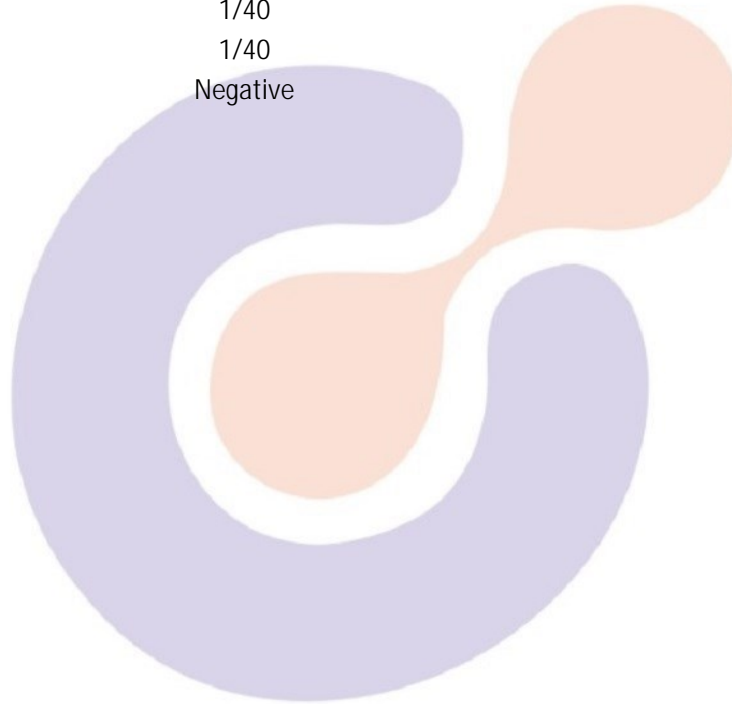

**CHARAK**



[Checked By]

Print.Date/Time: 12-03-2025 16:25:51

\*Patient Identity Has Not Been Verified. Not For Medicolegal

DR. NISHANT SHARMA  
PATHOLOGIST

DR. SHADAB  
PATHOLOGIST

*Aditi D Agarwal*  
DR. ADITI D AGARWAL  
PATHOLOGIST

Patient Name : Ms.BUSHRA	Visit No : CHA250044614
Age/Gender : 20 Y/F	Registration ON : 12/Mar/2025 01:20PM
<b>Lab No : 10141909</b>	Sample Collected ON : 12/Mar/2025 01:22PM
Referred By : SELF	Sample Received ON : 12/Mar/2025 01:33PM
Refer Lab/Hosp : CHARAK NA	Report Generated ON : 12/Mar/2025 03:26PM
Doctor Advice : WIDAL,CBC (WHOLE BLOOD)	



Test Name	Result	Unit	Bio. Ref. Range	Method
<b>CBC (COMPLETE BLOOD COUNT)</b>				
Hb	<b>10.3</b>	g/dl	12 - 15	Non Cyanide
R.B.C. COUNT	<b>5.20</b>	mil/cmm	3.8 - 4.8	Electrical Impedence
PCV	<b>33.2</b>	%	36 - 45	Pulse height detection
MCV	<b>63.4</b>	fL	80 - 96	calculated
MCH	<b>19.7</b>	pg	27 - 33	Calculated
MCHC	31	g/dL	30 - 36	Calculated
RDW	14.9	%	11 - 15	RBC histogram derivation
RETIC	2.1 %	%	0.5 - 2.5	Microscopy
TOTAL LEUCOCYTES COUNT	9990	/cmm	4000 - 10000	Flocytometry
<b>DIFFERENTIAL LEUCOCYTE COUNT</b>				
NEUTROPHIL	75	%	40 - 75	Flowcytometry
LYMPHOCYTES	<b>21</b>	%	25 - 45	Flowcytometry
EOSINOPHIL	1	%	1 - 6	Flowcytometry
MONOCYTE	3	%	2 - 10	Flowcytometry
BASOPHIL	<b>0</b>	%	00 - 01	Flowcytometry
PLATELET COUNT	187,000	/cmm	150000 - 450000	Elect Imped..
PLATELET COUNT (MANUAL)	187000	/cmm	150000 - 450000	Microscopy .
Absolute Neutrophils Count	<b>7,492</b>	/cmm	2000 - 7000	Calculated
Absolute Lymphocytes Count	2,098	/cmm	1000-3000	Calculated
Absolute Eosinophils Count	100	/cmm	20-500	Calculated
Absolute Monocytes Count	300	/cmm	200-1000	Calculated
Mentzer Index	12			
Peripheral Blood Picture	:			

Red blood cells are microcytic hypochromic. Platelets are adequate. No immature cells or parasite seen.

\*\*\* End Of Report \*\*\*



[Checked By]



DR. NISHANT SHARMA  
PATHOLOGIST

DR. SHADAB  
PATHOLOGIST

*Dr. Aditi D Agarwal*  
DR. ADITI D AGARWAL  
PATHOLOGIST