

292/05, Tulsidas Marg, Basement Chowk, Lucknow-226 003

Phone: 0522-4062223, 9305548277, 8400888844 9415577933, 9336154100, Tollfree No.: 8688360360

E-mail: charak1984@gmail.com

CMO Reg. No. RMEE 2445133 NABLReg. No. MC-2491 Certificate No. MIS-2023-0218

Patient Name : Mr.ABU BAKAR

Age/Gender : 43 Y/M

H.

Lab No : 10142513

Referred By : Dr.MANISH TANDON

Refer Lab/Hosp : CHARAK NA Visit No : CHA250045218

Registration ON : 13/Mar/2025 12:58PM Sample Collected ON : 13/Mar/2025 12:58PM

Sample Received ON

CHARAK

Report Generated ON : 13/Mar/2025 03:14PM

ECG-REPORT

RATE 97 bpm

* RHYTHM Normal

* P wave Normal

* PR interval Normal

* QRS Axis Normal

> Duration Normal

> Configuration Normal

* ST-T Changes None

* QT interval

* QTc interval Sec.

* Other

ECG WITH IN NORMAL LIMITS OPINION:

(FINDING TO BE CORRELATED CLINICALLY)

[DR. RAJIV RASTOGI, MD, DM]

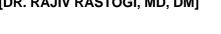





292/05, Tulsidas Marg, Basement Chowk, Lucknow-226 003

Phone: 0522-4062223, 9305548277, 8400888844 9415577933, 9336154100, Tollfree No.: 8688360360

E-mail: charak1984@gmail.com

CMO Reg. No. RMEE 2445133 NABL Reg. No. MC-2491 Certificate No. MIS-2023-0218

Patient Name : Mr.ABU BAKAR Visit No : CHA250045218

 Age/Gender
 : 43 Y/M
 Registration ON
 : 13/Mar/2025 12:58PM

 Lab No
 : 10142513
 Sample Collected ON
 : 13/Mar/2025 12:58PM

Referred By : Dr.MANISH TANDON Sample Received ON

Refer Lab/Hosp : CHARAK NA Report Generated ON : 13/Mar/2025 02:22PM

ULTRASOUND STUDY OF WHOLE ABDOMEN

- <u>Liver</u> is mildly enlarged in size~155mm and shows mild inhomogeneous echotexture of liver parenchyma. No intrahepatic biliary radicle dilatation is seen. No space occupying lesion is seen. Hepatic veins and IVC are seen normally.
- <u>Gall bladder</u> is normal in size and shows anechoic lumen. No calculus / mass lesion is seen. **GB** wall is mildly thickened and edematous.
- **CBD** is normal at porta. No obstructive lesion is seen.
- **Portal vein** Portal vein is normal at porta.
- <u>Pancreas</u> is normal in size and shows homogenous echotexture of parenchyma. PD is not dilated. No parenchymal calcification is seen. No peripancreatic collection is seen.
- <u>Spleen</u> is moderately enlarged in size and shows homogenous echotexture of parenchyma. No SOL is seen.
- No retroperitoneal adenopathy is seen.
- Minimal interbowel fluid is seen.
- <u>Both kidneys</u> are normal in size and position. No hydronephrosis is seen. No calculus or mass lesion is seen. Cortico-medullary differentiation is well maintained. Parenchymal thickness is normal. No scarring is seen. Right kidney measures 85 x 39 mm in size. Left kidney measures 99 x 39 mm in size.
- <u>Ureters</u> Both ureters are not dilated. UVJ are seen normally.
- <u>Urinary bladder</u> is normal in contour with anechoic lumen. No calculus or mass lesion is seen. UB walls are not thickened.
- Bilateral seminal vesicles are seen normally.
- **Prostrate** is normal in size, measures 32 x 27 x 32mm with weight of 15gms and shows homogenous echotexture of parenchyma. No mass lesion is seen.
- Few well defined iso to hypoechoic lesions are seen in anterior abdominal wall measuring upto~ 27 x 19mm----lipoma.

OPINION:

- MILD HEPATOMEGALY WITH MILD INHOMOGENEOUS ECHOTEXTURE OF LIVER PARENCHYMA WITH MILDLY THICKENED AND EDEMATOUS GB WALL WITH MODERATE SPLENOMEGALY WITH MINIMAL INTERBOWEL FLUID.....ADV: LFT and viral marker.
- ANTERIOR ABDOMINAL WALL LIPOMAS.

Clinical correlation is necessary.

[DR. R.K. SINGH, MD]

Transcribed By: Purvi





292/05, Tulsidas Marg, Basement Chowk, Lucknow-226 003
Phone: 0522-4062223 9305548277 8400888844

Phone: 0522-4062223, 9305548277, 8400888844 9415577933, 9336154100, Tollfree No.: 8688360360

: CHA250045218

E-mail: charak1984@gmail.com

CMO Reg. No. RMEE 2445133 NABL Reg. No. MC-2491 Certificate No. MIS-2023-0218

Patient Name : Mr. ABU BAKAR Visit No

 Age/Gender
 : 43 Y/M
 Registration ON
 : 13/Mar/2025 12:58PM

 Lab No
 : 10142513
 Sample Collected ON
 : 13/Mar/2025 12:58PM

Referred By : Dr. MANISH TANDON Sample Received ON

Refer Lab/Hosp : CHARAK NA Report Generated ON : 13/Mar/2025 02:05PM

SKIAGRAM ABDOMEN (ERECT) AP VIEW

- No free gas is seen under both dome of diaphragm.
- No abnormal air fluid levels are seen.
- Linear opacities are seen in right lower lung ? atelectasis.

Clinical correlation is necessary.

[DR. RAJESH KUMAR SHARMA, MD]

Transcribed by Gausiya

*** End Of Report ***



