

Patient Name : Mr.ABHINANDAN NISHAD	Visit No : CHA250043917
Age/Gender : 24 Y/M	Registration ON : 11/Mar/2025 01:42PM
<b>Lab No : 10141212</b>	Sample Collected ON : 11/Mar/2025 01:45PM
Referred By : Dr.KGMU	Sample Received ON : 11/Mar/2025 01:45PM
Refer Lab/Hosp : CHARAK NA	Report Generated ON : 14/Mar/2025 09:28AM
Doctor Advice : TB GOLD (3 metropolis tubes),PPD,TORCH PROFILE	



**PPD**

MANTOUX TEST

TEST	PATIENT VALUE	UNITS
Dose	0.1 ml of 10 IU P.P.D.	
Route	Injected Intradermally	
Time	72 hrs.	
Erythema	24	mm.
Induration	22	mm.
Remark	POSITIVE	

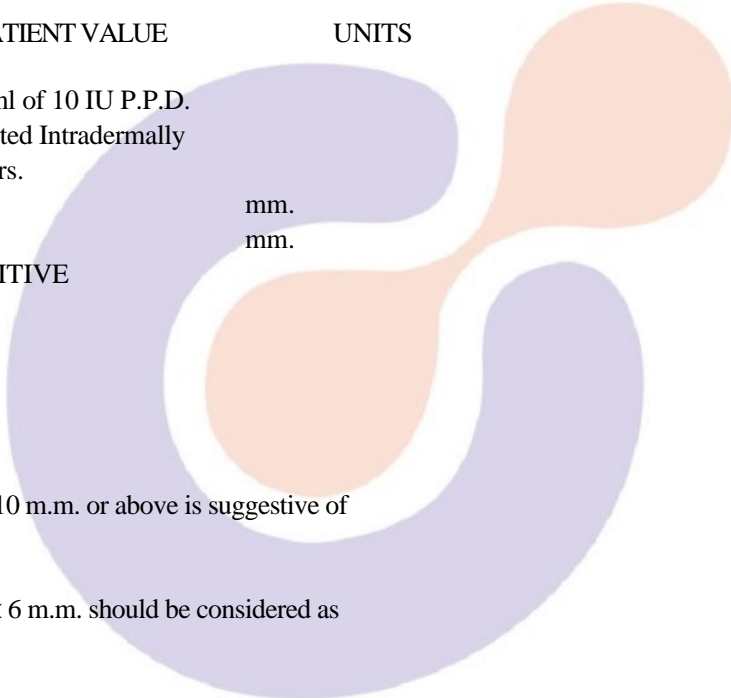

\* Interpretation

Positive reaction  
Induration & erythema of 10 m.m. or above is suggestive of positive screening.

Negative reaction  
Induration & erythema of < 6 m.m. should be considered as negative screening.

Doubtful case  
Induration & erythema of 6-9 m.m. diameter (may due to atypical mycobacterium).

Limitation of the test  
The condition like measles, mumps, polio, malignancy, Hodgkin may hinder the activity gives false negative result.  
A positive reaction does not always indicate active disease.

\*\*\* End Of Report \*\*\*

[Checked By]

Print.Date/Time: 14-03-2025 10:00:18

\*Patient Identity Has Not Been Verified. Not For Medicolegal



DR. NISHANT SHARMA    DR. SHADAB    Dr. SYED SAIF AHMAD  
PATHOLOGIST            PATHOLOGIST            MD (MICROBIOLOGY)