

PR

292/05, Tulsidas Marg, Basement Chowk, Lucknow-226 003

Phone: 0522-4062223, 9305548277, 8400888844 9415577933, 9336154100, Tollfree No.: 8688360360

E-mail: charak1984@gmail.com

CMO Reg. No. RMEE 2445133 NABL Reg. No. MC-2491 Certificate No. MIS-2023-0218

Patient Name : Ms. DHANNO Visit No : CHA250045570

 Age/Gender
 : 80 Y/F
 Registration ON
 : 15/Mar/2025 07:57AM

 Lab No
 : 10142865
 Sample Collected ON
 : 15/Mar/2025 07:57AM

Referred By : Dr. YOGESH CHANDRA Sample Received ON :

Refer Lab/Hosp : CHARAK NA Report Generated ON : 15/Mar/2025 09:39AM

ULTRASOUND STUDY OF WHOLE ABDOMEN

- <u>Liver</u> is mildly enlarged in size (~159mm) and shows increased echotexture of liver parenchyma. No intrahepatic biliary radicle dilatation is seen. No space occupying lesion is seen. Hepatic veins and IVC are seen normally.
- <u>Gall bladder</u> is normal in size and shows anechoic lumen. No calculus/mass lesion is seen. GB walls are not thickened.
- CBD is normal at porta. No obstructive lesion is seen.
- Portal vein is normal at porta.
- <u>Pancreas</u> is normal in size and shows homogenous echotexture of parenchyma. PD is not dilated. No parenchymal calcification is seen. No peripancreatic collection is seen.
- <u>Spleen</u> is normal in size and shows homogenous echotexture of parenchyma. No SOL is seen.
- No retroperitoneal adenopathy is seen.
- No ascites is seen.
- Right kidney is normal in size and position. No hydronephrosis is seen. Renal parenchymal echogenicity is increased (Grade-I) with just maintained corticomedullary differentiation. A simple cortical cyst is seen at upper pole measuring approx 9.8 x 8.5mm. No calculus is seen. No scarring is seen. Right kidney measures 84 x 39 mm in size.
- <u>Left kidney</u> is **small in size** and normal in position. Renal parenchymal echogenicity is increased (Grade-III) with loss of cortico-medullary differentiation. No hydronephrosis is seen. No calculus or mass lesion is seen. No scarring is seen. Left kidney measures 69 x 31 mm in size.
- <u>Ureters</u> Both ureters are not dilated. UVJ are seen normally.
- <u>Urinary bladder</u> is *partially distended* with anechoic lumen. No calculus or mass lesion is seen. UB walls are not thickened.
- <u>Uterus</u> is atrophic.
- No adnexal mass lesion is seen.
- A defect of size approx 21mm is seen in anterior abdominal wall in supraumblical region through which bowel as a content.

OPINION:

- MILD HEPATOMEGALY WITH FATTY INFILTRATION OF LIVER GRADE-I.
- LEFT GRADE-III MEDICAL RENAL DISEASE (ADV: RFT CORRELATION).
- SIMPLE RIGHT RENAL CORTICAL CYST WITH RIGHT INCREASED RENAL PARENCHYMAL ECHOGENICITY (GRADE-I) WITH JUST MAINTAINED CORTICO-MEDULLARY DIFFERENTIATION.
- SUPRAUMBLICAL HERNIA.

Clinical correlation is necessary.

[DR. R. K. SINGH, MD]







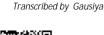

292/05, Tulsidas Marg, Basement Chowk, Lucknow-226 003
Phone: 0522-4062223 9305548277 8400888844

Phone: 0522-4062223, 9305548277, 8400888844 9415577933, 9336154100, Tollfree No.: 8688360360

E-mail: charak1984@gmail.com

CMO Reg. No. RMEE 2445133 NABL Reg. No. MC-2491 Certificate No. MIS-2023-0218

Patient Name : Ms. DHANNO

Age/Gender : 80 Y/F

Lab No : 10142865

Referred By : Dr.YOGESH CHANDRA

Refer Lab/Hosp : CHARAK NA

Visit No : CHA250045570

Registration ON : 15/Mar/2025 07:57AM Sample Collected ON : 15/Mar/2025 07:57AM

Sample Received ON

Report Generated ON : 15/Mar/2025 09: 39AM

*** End Of Report ***



