

292/05, Tulsidas Marg, Basement Chowk, Lucknow-226 003 Phone : 0522-4062223, 9305548277, 8400888844 9415577933, 9336154100, Tollfree No.: 8688360360 E-mail : charak1984@gmail.com

CMO Reg. No. RMEE 2445133 NABL Reg. No. MC-2491 Certificate No. MIS-2023-0218

Patient Name	: MasterZAIDAAN	Visit No	: CHA250045647
Age/Gender	: 3 Y/M	Registration ON	: 15/Mar/2025 10:16AM
Lab No	: 10142942	Sample Collected ON	: 15/Mar/2025 10:16AM
Referred By	: Dr.AK RASTOGI	Sample Received ON	:
Refer Lab/Hosp	: CHARAK NA	Report Generated ON	: 15/Mar/2025 10:51AM

## CT STUDY OF HEAD

## **Infratentorial**

ЪR

- Cerebellopontine angle and prepontine cisterns are seen normally.
- Fourth ventricle is normal in size and midline in location.
- Cerebellar parenchyma and brain stem appears to be normal.

## Supratentorial

- Bilateral cerebral parenchyma shows normal gray and white matter differentiation.
- Third and both lateral ventricles are normal in size.
- Basal cisterns are clear.
- No midline shift is seen.

## IMPRESSION:

• NO EVIDENCE SUGGESTIVE OF ANY FOCAL PARENCHYMAL DISEASE OR ANY SPACE OCCUPYING LESION IS IDENTIFIED.

Clinical correlation is necessary.

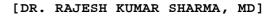

TRANSCRIBED BY: ANUP

\*\*\* End Of Report \*\*\*

