

РR

292/05, Tulsidas Marg, Basement Chowk, Lucknow-226 003 Phone : 0522-4062223, 9305548277, 8400888844 9415577933, 9336154100, Tollfree No.: 8688360360 E-mail : charak1984@gmail.com

CMO Reg. No. RMEE 2445133 NABL Reg. No. MC-2491 Certificate No. MIS-2023-0218

Patient Name	: Mr.RAJNEESH	Visit No	: CHA250045757
Age/Gender	: 40 Y/M	Registration ON	: 15/Mar/2025 12:17PM
Lab No	: 10143052	Sample Collected ON	: 15/Mar/2025 12:17PM
Referred By	: Dr.AK MISHRA	Sample Received ON	:
Refer Lab/Hosp	: CHARAK NA	Report Generated ON	: 15/Mar/2025 01:36PM

## **ULTRASOUND STUDY OF WHOLE ABDOMEN**

Compromised assessment due to excessive bowel gases.

- <u>Liver</u> is mildly enlarged in size and shows increased echotexture of liver parenchyma. No intrahepatic biliary radicle dilatation is seen. No space occupying lesion is seen. Hepatic veins and IVC are seen normally.
- <u>Gall bladder</u> is normal in size and shows anechoic lumen. No calculus / mass lesion is seen. GB walls are not thickened.
- **<u>CBD</u>** is normal at porta. No obstructive lesion is seen.
- **<u>Portal vein</u>** Portal vein is normal at porta.
- **<u>Pancreas</u>** is normal in size and shows homogenous echotexture of parenchyma. PD is not dilated. No parenchymal calcification is seen. No peripancreatic collection is seen.
- **<u>Spleen</u>** is normal in size and shows homogenous echotexture of parenchyma. No SOL is seen.
- No retroperitoneal adenopathy is seen. No ascites is seen.
- <u>Both kidneys</u> are normal in size and position. No hydronephrosis is seen. Left kidney shows few calculi measuring 5mm, 2.8mm at upper pole and 13.5mm at lower pole. Left pelvicalyeal system is minimally dilated. No mass lesion is seen. Cortico-medullary differentiation is well maintained. Parenchymal thickness is normal. No scarring is seen. Right kidney measures 85 x 39 mm in size. Left kidney measures 99 x 39 mm in size.
- **<u>Ureters</u>** Both ureters are not dilated. UVJ are seen normally.
- <u>Urinary bladder</u> is partially distended with anechoic lumen. No calculus or mass lesion is seen. UB walls are not thickened.
- Bilateral seminal vesicles are seen normally.
- <u>Prostrate</u> is borderline enlarged in size, measures 30 x 39 x 36 mm with weight of 20gms and shows homogenous echotexture of parenchyma. No mass lesion is seen.
  OPINION:
- MILD HEPATOMEGALY WITH FATTY INFILTRATION OF LIVER GRADE-I.
- LEFT RENAL CALCULUS WITH MINIMALLY DILATED LEFT PELVICALYEAL SYSTEM .
- BORDERLINE PROSTATOMEGALY.

(Possibility of acid peptic disease could not be ruled out). Clinical correlation is necessary.

[DR. R.K. SINGH, MD]

Transcribed By: Purvi





292/05, Tulsidas Marg, Basement Chowk, Lucknow-226 003 Phone: 0522-4062223, 9305548277, 8400888844 9415577933, 9336154100, Tollfree No.: 8688360360 E-mail: charak1984@gmail.com

CMO Reg. No. RMEE 2445133 NABL Reg. No. MC-2491 Certificate No. MIS-2023-0218

Patient Name	: Mr.RAJNEESH	Visit No	: CHA250045757
Age/Gender	: 40 Y/M	Registration ON	: 15/Mar/2025 12:17PM
Lab No	: 10143052	Sample Collected ON	: 15/Mar/2025 12:17PM
Referred By	: Dr.AK MISHRA	Sample Received ON	:
Refer Lab/Hosp	: CHARAK NA	Report Generated ON	: 15/Mar/2025 02:26PM

## SKIAGRAM CHEST PA VIEW

- Both lung fields are clear.
- Bilateral hilar shadows are normal.
- Cardiac shadow is within normal limits.
- Both CP angles are clear.
- Soft tissue and body cage are seen normally.
- Both domes of diaphragm are sharply defined. **OPINION**
- NO ACTIVE LUNG PARENCHYMAL LESION IS DISCERNIBLE.

Clinical correlation is necessary.

Transcribed By: Purvi

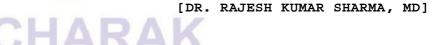

\*\*\* End Of Report \*\*\*

