

Patient Name	: MasterADVIK SINGH	Visit No	: CHA250045805
Age/Gender	: 8 Y/M	Registration ON	: 15/Mar/2025 12:55PM
<b>Lab No</b>	<b>: 10143100</b>	Sample Collected ON	: 15/Mar/2025 12:55PM
Referred By	: Dr.ABHISHEK BANSAL	Sample Received ON	:
Refer Lab/Hosp	: CHARAK NA	Report Generated ON	: 15/Mar/2025 02:29PM

**SKIAGRAM ABDOMEN (ERECT) AP VIEW**

- No free gas is seen under both dome of diaphragm.
- No abnormal air fluid levels are seen.

Clinical correlation is necessary.

[DR. RAJESH KUMAR SHARMA, MD]

Transcribed By: Purvi



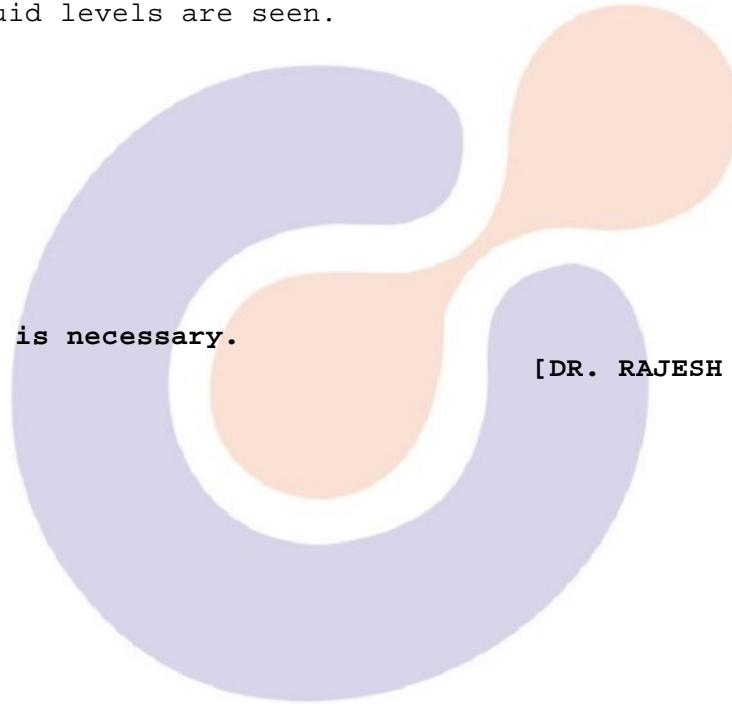

CHARAK



Patient Name	: MasterADVIK SINGH	Visit No	: CHA250045805
Age/Gender	: 8 Y/M	Registration ON	: 15/Mar/2025 12:55PM
<b>Lab No</b>	<b>: 10143100</b>	Sample Collected ON	: 15/Mar/2025 12:55PM
Referred By	: Dr.ABHISHEK BANSAL	Sample Received ON	:
Refer Lab/Hosp	: CHARAK NA	Report Generated ON	: 15/Mar/2025 03:41PM

**CT WHOLE ABDOMEN**

**CECT STUDY OF WHOLE ABDOMEN**

- **Liver** is normal in size, and shows normal density of parenchyma. No intrahepatic biliary radicle dilatation is seen. No space occupying lesion is seen. Hepatic veins and IVC are seen normally.
- **Gall bladder** is normal in size and shows normal lumen. No mass lesion is seen. GB walls are not thickened. (CT is not modality of choice for biliary and gall bladder calculi, USG is advised for the same).
- **CBD** is normal at porta. No obstructive lesion is seen.
- **Portal vein** Portal vein is normal at porta.
- **Pancreas** is normal in size and shows homogenous density of parenchyma. PD is not dilated. No parenchymal calcification is seen. No peripancreatic collection is seen.
- **Spleen** is normal in size and shows homogenous density of parenchyma. No SOL is seen.
- **Both Kidneys** are normal in size and position. No hydronephrosis is seen. No calculus or mass lesion is seen.
- **Both Ureters** are normal in course and caliber.
- No retroperitoneal adenopathy is seen.
- Mild free fluid is seen in peritoneal cavity .
- **Urinary Bladder** is normal in contour with normal lumen. No calculus or mass lesion is seen. UB walls are not thickened
- Opacified small bowel loops are prominent No abnormally thickened / edematous bowel loop is seen.No bowel origin mass lesion is seen.
- The appendix is slightly dilated [ measuring up to 13mm in diameter ] and shows appendicolith in lumen with thickening and enhancement of wall. Loculated and inter-loop fluid is seen in right lumbar region and in right iliac fossa.

**OPINION:**

ACUTE APPENDICITIS WITH APPENDICOLITH IN LUMEN WITH LOCULATED INTER-LOOP FLUID IN RIGHT LUMBAR REGION AND IN RIGHT ILIAC FOSSA WITH MILD FREE FLUID IN PERITONEAL CAVITY ....POST APPENDICITIS COLLECTION [ ?? SEALED OFF APPENDICIAL PERFORATION ] .

PROMINENT SMALL BOWEL LOOPS

Clinical correlation is necessary.

[DR. RAJESH KUMAR SHARMA, MD]

transcribed by: anup

\*\*\* End Of Report \*\*\*

