Patient Name : Ms.SHREYA RASTOGI  
Age/Gender : 26 Y/F  
**Lab No : 10143466**  
Referred By : Dr.LAV KUMAR KACKER  
Refer Lab/Hosp : CHARAK NA

Visit No : CHA250046171  
Registration ON : 16/Mar/2025 09:40AM  
Sample Collected ON : 16/Mar/2025 09:40AM  
Sample Received ON :  
Report Generated ON : 16/Mar/2025 10:20AM

**ECG -REPORT**

RATE : 96 bpm  
\* RHYTHM : Normal  
\* P wave : Normal  
\* PR interval : Normal  
\* QRS Axis : Normal  
Duration : Normal  
Configuration : Normal  
\* ST-T Changes : None  
\* QT interval :  
\* QTc interval : Sec.  
\* Other :



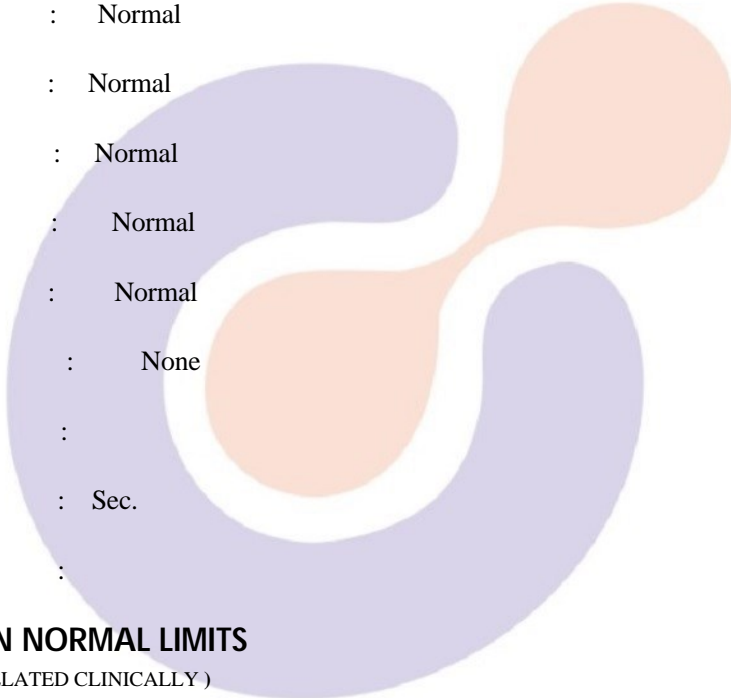

**OPINION: ECG WITH IN NORMAL LIMITS**  
(FINDING TO BE CORRELATED CLINICALLY)

[DR. PANKAJ RASTOGI, MD, DM]

**CHARAK**



Patient Name	: Ms.SHREYA RASTOGI	Visit No	: CHA250046171
Age/Gender	: 26 Y/F	Registration ON	: 16/Mar/2025 09:40AM
<b>Lab No</b>	<b>: 10143466</b>	Sample Collected ON	: 16/Mar/2025 09:40AM
Referred By	: Dr.LAV KUMAR KACKER	Sample Received ON	:
Refer Lab/Hosp	: CHARAK NA	Report Generated ON	: 16/Mar/2025 11:07AM

### **ULTRASOUND STUDY OF WHOLE ABDOMEN**

- **Liver** is normal in size, and shows homogenous echotexture of liver parenchyma. No intrahepatic biliary radicle dilatation is seen. No space occupying lesion is seen. Hepatic veins and IVC are seen normally.
- **Gall bladder** is normal in size and shows two floating calculi in neck and fundus region measuring 14mm and 8.6mm. No mass lesion is seen. GB walls are not thickened.
- **CBD** is normal at porta. No obstructive lesion is seen.
- **Portal vein** Portal vein is normal at porta.
- **Pancreas** is normal in size and shows homogenous echotexture of parenchyma. PD is not dilated. No parenchymal calcification is seen. No peripancreatic collection is seen.
- **Spleen** is normal in size and shows homogenous echotexture of parenchyma. No SOL is seen.
- No retroperitoneal adenopathy is seen.
- No ascites is seen.
- **Both kidneys** are normal in size and position. No hydronephrosis is seen. No calculus or mass lesion is seen. Cortico-medullary differentiation is well maintained. Parenchymal thickness is normal. No scarring is seen. Right kidney measures 83 x 48 mm in size. Left kidney measures 94 x 37 mm in size.
- **Ureters** Both ureters are not dilated. UVJ are seen normally.
- **Urinary bladder** is normal in contour with anechoic lumen. No calculus or mass lesion is seen. UB walls are not thickened.
- **Uterus** is normal in size, measures 81 x 34 x 45 mm and shows homogenous myometrial echotexture. Endometrial thickness measures 3.0 mm. No endometrial collection is seen. No mass lesion is seen.
- **Cervix** is normal.
- **Both ovaries** are normal in size and echotexture.
- No adnexal mass lesion is seen.
- No free fluid is seen in Cul-de-Sac.

### **OPINION:**

- **CHOLELITHIASIS .**

**Clinical correlation is necessary.**

**[ [DR. R. K. SINGH, MD]]**



Patient Name	: Ms.SHREYA RASTOGI	Visit No	: CHA250046171
Age/Gender	: 26 Y/F	Registration ON	: 16/Mar/2025 09:40AM
<b>Lab No</b>	<b>: 10143466</b>	Sample Collected ON	: 16/Mar/2025 09:40AM
Referred By	: Dr.LAV KUMAR KACKER	Sample Received ON	:
Refer Lab/Hosp	: CHARAK NA	Report Generated ON	: 16/Mar/2025 01:54PM

**SKIAGRAM CHEST PA VIEW**

- Both lung fields are clear.
- Bilateral hilar shadows are normal.
- Cardiac shadow is within normal limits.
- Both CP angles are clear.
- Soft tissue and bony cage are seen normally.
- Both domes of diaphragm are sharply defined.

**IMPRESSION:**

- NO ACTIVE LUNG PARENCHYMAL LESION IS DISCERNIBLE.

Clinical correlation is necessary.

[DR. RAJESH KUMAR SHARMA, MD]

transcribed by: anup

CHARAK

\*\*\* End Of Report \*\*\*

