

Я

292/05, Tulsidas Marg, Basement Chowk, Lucknow-226 003 Phone: 0522-4062223, 9305548277, 8400888844 9415577933, 9336154100, Tollfree No.: 8688360360 E-mail: charak1984@gmail.com

CMO Reg. No. RMEE 2445133 NABL Reg. No.MC-2491 Certificate No. MIS-2023-0218

Patient Name	: Mr.SALMAN HUSAIN	Visit No	: CHA250046396
Age/Gender	: 25 Y/M	Registration ON	: 16/Mar/2025 01:32PM
Lab No	: 10143691	Sample Collected ON	: 16/Mar/2025 01:32PM
Referred By	: Dr.AHATISHAM KHAN	Sample Received ON	:
Refer Lab/Hosp	: CHARAK NA	Report Generated ON	: 16/Mar/2025 03:04PM

SKIAGRAM CHEST PA VIEW

- Both lung fields are clear.
- Bilateral hilar shadows are normal.
- Cardiac shadow is within normal limits.
- Both CP angles are clear.
- Soft tissue and body cage are seen normally.
- Both domes of diaphragm are sharply defined. **OPINION**
- NO ACTIVE LUNG PARENCHYMAL LESION IS DISCERNIBLE.

Clinical correlation is necessary.

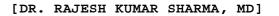

*** End Of Report ***

