Patient Name : Mr.EHTISHAMUL HAQ	Visit No : CHA250046491
Age/Gender : 66 Y/M	Registration ON : 16/Mar/2025 04: 26PM
Lab No : 10143786	Sample Collected ON : 16/Mar/2025 04: 27PM
Referred By : Dr.ROHAN BAJPAI	Sample Received ON : 16/Mar/2025 04: 29PM
Refer Lab/Hosp : CGHS (BILLING)	Report Generated ON : 16/Mar/2025 05: 15PM
Doctor Advice : PSA-TOTAL,CALCIUM,URINE COM. EXMAMINATION,KIDNEY FUNCTION TEST - I,CBC+ESR	



Test Name	Result	Unit	Bio. Ref. Range	Method
SERUM CALCIUM				
CALCIUM	10	mg/dl	8.8 - 10.2	dapta / arsenazo III



CHARAK

[Checked By]

Print.Date/Time: 16-03-2025 18:50:35

*Patient Identity Has Not Been Verified. Not For Medicolegal



DR. NISHANT SHARMA
PATHOLOGIST

DR. SHADAB
PATHOLOGIST

Aditi D Agarwal
DR. ADITI D AGARWAL
PATHOLOGIST

Patient Name : Mr.EHTISHAMUL HAQ Visit No : CHA250046491
Age/Gender : 66 Y/M Registration ON : 16/Mar/2025 04: 26PM
Lab No : 10143786 Sample Collected ON : 16/Mar/2025 04: 27PM
Referred By : Dr.ROHAN BAJPAI Sample Received ON : 16/Mar/2025 04: 32PM
Refer Lab/Hosp : CGHS (BILLING) Report Generated ON : 16/Mar/2025 05: 16PM
Doctor Advice : PSA-TOTAL,CALCIUM,URINE COM. EXMAMINATION,KIDNEY FUNCTION TEST - I,CBC+ESR



Test Name	Result	Unit	Bio. Ref. Range	Method
CBC+ESR (COMPLETE BLOOD COUNT)				
Hb	10.0	g/dl	12 - 15	Non Cyanide
R.B.C. COUNT	3.10	mil/cmm	3.8 - 4.8	Electrical Impedence
PCV	30.6	%	36 - 45	Pulse hieght detection
MCV	97.8	fL	80 - 96	calculated
MCH	31.9	pg	27 - 33	Calculated
MCHC	32.7	g/dL	30 - 36	Calculated
RDW	15.2	%	11 - 15	RBC histogram derivation
RETIC	1.0 %	%	0.5 - 2.5	Microscopy
TOTAL LEUCOCYTES COUNT	12600	/cmm	4000 - 10000	Flocytometry
DIFFERENTIAL LEUCOCYTE COUNT				
NEUTROPHIL	86	%	40 - 75	Flowcytometry
LYMPHOCYTE	8	%	20-40	Flowcytometry
EOSINOPHIL	1	%	1 - 6	Flowcytometry
MONOCYTE	5	%	2 - 10	Flowcytometry
BASOPHIL	0	%	00 - 01	Flowcytometry
PLATELET COUNT	138,000	/cmm	150000 - 450000	Elect Imped..
PLATELET COUNT (MANUAL)	150000	/cmm	150000 - 450000	Microscopy .
Mentzer Index	32			
Peripheral Blood Picture	:			

Red blood cells are normocytic normochromic. WBCs show neutrophilic leukocytosis. Platelets are adequate with gaint form. No parasite seen.



[Checked By]



MC-2491 Print.Date/Time: 16-03-2025 18:50:39
*Patient Identity Has Not Been Verified. Not For Medicolegal

DR. NISHANT SHARMA
PATHOLOGIST

DR. SHADAB
PATHOLOGIST

Aditi D Agarwal
DR. ADITI D AGARWAL
PATHOLOGIST

Patient Name : Mr.EHTISHAMUL HAQ	Visit No : CHA250046491
Age/Gender : 66 Y/M	Registration ON : 16/Mar/2025 04: 26PM
Lab No : 10143786	Sample Collected ON : 16/Mar/2025 04: 27PM
Referred By : Dr.ROHAN BAJPAI	Sample Received ON : 16/Mar/2025 04: 29PM
Refer Lab/Hosp : CGHS (BILLING)	Report Generated ON : 16/Mar/2025 06: 14PM
Doctor Advice : PSA-TOTAL,CALCIUM,URINE COM. EXMAMINATION,KIDNEY FUNCTION TEST - I,CBC+ESR	



Test Name	Result	Unit	Bio. Ref. Range	Method
KIDNEY FUNCTION TEST - I				
Sample Type : SERUM				
BLOOD UREA	183.00	mg/dl	15 - 45	Urease, UV, Serum
CREATININE	2.40	mg/dl	0.50 - 1.40	Alkaline picrate-kinetic
SODIUM Serum	125.0	MEq/L	135 - 155	ISE Direct
POTASSIUM Serum	4.7	MEq/L	3.5 - 5.5	ISE Direct

*** End Of Report ***



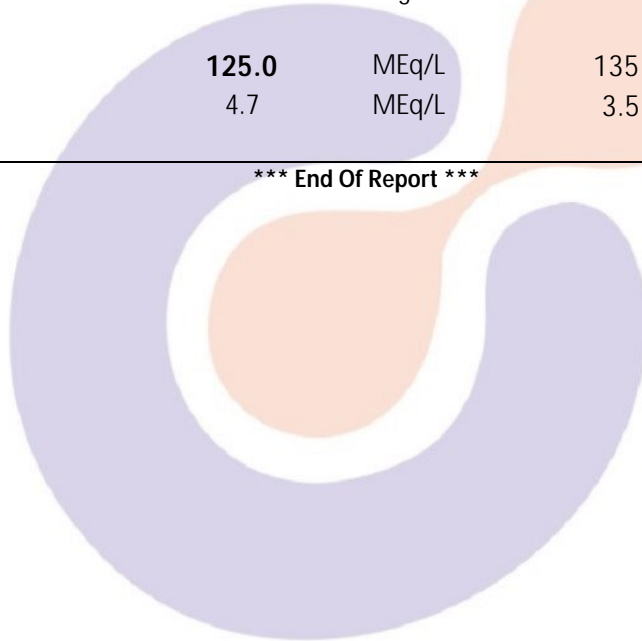

CHARAK



MC-2491

Print.Date/Time: 16-03-2025 18:50:41

*Patient Identity Has Not Been Verified. Not For Medicolegal

[Checked By]



DR. NISHANT SHARMA
PATHOLOGIST

DR. SHADAB
PATHOLOGIST

Dr. Aditi D Agarwal
DR. ADITI D AGARWAL
PATHOLOGIST