

292/05, Tulsidas Marg, Basement Chowk, Lucknow-226 003 Phone : 0522-4062223, 9305548277, 8400888844 9415577933, 9336154100, Tollfree No.: 8688360360 E-mail : charak1984@gmail.com

CMO Reg. No. RMEE 2445133 NABL Reg. No. MC-2491 Certificate No. MIS-2023-0218

Patient Name	: MasterANIRUDH	Visit No	: CHA250047078
Age/Gender	: 6 M 7 D/M	Registration ON	: 17/Mar/2025 12:54PM
Lab No	: 10144373	Sample Collected ON	: 17/Mar/2025 12:54PM
Referred By	: Dr.KGMU	Sample Received ON	:
Refer Lab/Hosp	: CHARAK NA	Report Generated ON	: 17/Mar/2025 02:21PM

## HRSG ULTRASOUND STUDY OF INGUINO-SCROTAL REGION Study performed with 10.0MHz high frequency linear probe.

- <u>Right testis</u> is not visualized in right scrotal sac. It is seen in right inguinal region, it approximately measures 16 x 15 x 7.1 mm with volume 0.98cc in size and shows homogenous echotexture. No mass lesion is seen.
- <u>Left testis</u> is normal in size, it approximately measures 12 x 11 x 8.4 mm with volume 0.60cc in size and shows homogenous echotexture. No mass lesion is seen.
- No evidence of any Fluid collection is seen in the scrotal sac on either side.
- Bilateral epididymis is seen normally.

## IMPRESSION:

РR

• ? UNDESCENDED RIGHT TESTIS.

## Clinical correlation is necessary.

Transcribed by Gausiya

[DR. R. K. SINGH, MD]

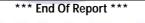

CHARAK

